

## **Negative Pressure Wound Therapy**

Application Notes and Clinical Evidence





## Negative Pressure Wound Therapy Clinical Evidence

#### **Endoform® plus NPWT Reduces Time to Heal**

Prospective case controlled study of chronic diabetic foot ulcerations.

N=10 DFU - Endoform® plus NPWT vs N=10 DFU - NPWT alone.

Addition of Endoform® in combination with NPWT reduced time to closure by 18% (1.3 weeks).

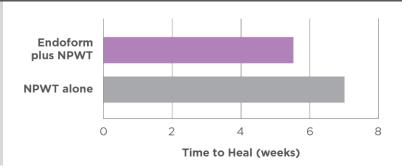

Previous excisional debridement of infected dorsal medial foot wound. Weekly debridement with application of Endoform® plus NPWT

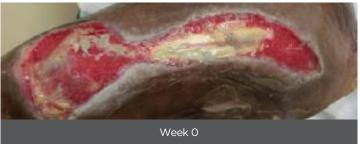

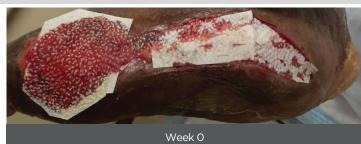



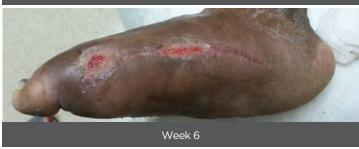

Vidovic, G. and P. Sykes (2016). The use of an ovine collagen extracellular matrix dressing in conjunction with negative pressure wound therapy in the management of chronic diabetic foot ulcers. Symposium on Advanced Wound Care - Fall, Los Vegas, NA.



#### Endoform® - High Flow: with larger apertures for wounds with a variable level of exudate

- Ideal for use with Negative Pressure Wounds Therapy (NPWT).
- Available in both Natural and Antimicrobial presentations.





### Negative Pressure Wound Therapy Clinical Evidence

#### **Trans Metatarsal Amputation**

55-Year-old diabetic female. Partial 3<sup>rd</sup> and 4<sup>th</sup> ray resection. Three weeks Endoform® plus NPWT, then Endoform® alone. 100% Epithelialization at week 19.

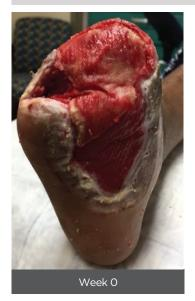

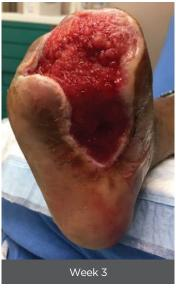

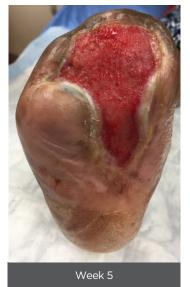

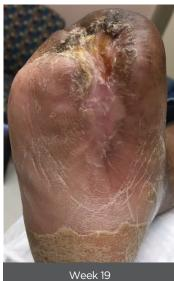

 $Silverman, A.\ and\ G.\ Valentine\ (2018).\ Use\ of\ Ovine\ Extracellular\ Matrix\ in\ Post-Surgical\ Wounds: A\ Case\ Series.\ Symposium\ for\ Advanced\ Wound\ Care\ -\ Fall,\ Las\ Vegas,\ NV.$ 



#### **Charcot Deformity**

55-Year-old diabetic male. Two year old non-healing wound resulting from a Charcot deformity. Two weeks management with Endoform®, plus NPWT, then Endoform® alone. Closed at week 27.

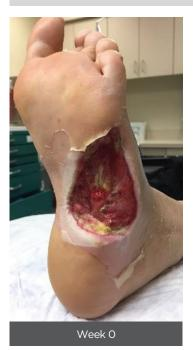

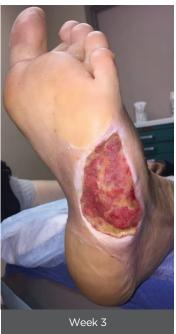

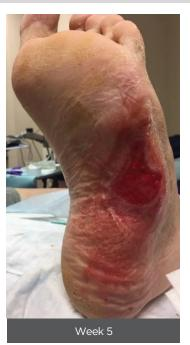

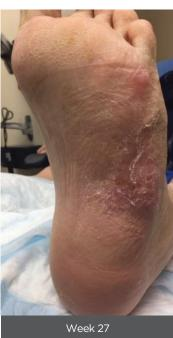

Silverman, A. and G. Valentine (2018). Use of Ovine Extracellular Matrix in Post-Surgical Wounds: A Case Series. Symposium for Advanced Wound Care - Fall, Las Vegas, NV.





### Negative Pressure Wound Therapy Clinical Evidence

#### **Compartment Syndrome**

70-Year-old female. Coronary artery disease, diabetes, hypercholesterolemia and Peripheral vascular disease. Underwent fasciectomy, then Endoform® plus NPWT for three weeks.

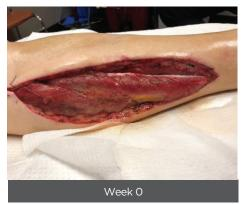

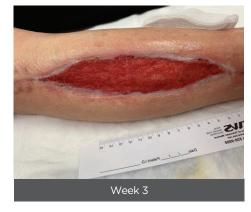

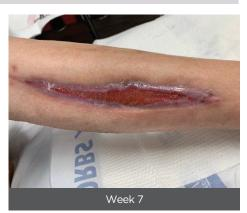

Courtesy of Naz Wahab, MD, Las Vegas, NV (2019).

#### Diabetic Foot Ulcer – Wet Gangrene

70-Year-old female. Diabetes, peripheral neuropathy, peripheral arterial disease, hypertension, end-stage renal disease and on haemodialysis. Managed with Endoform® plus NPWT for eight weeks, then Endoform® alone. Wound closed at week 24.

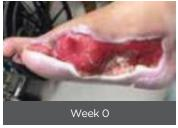

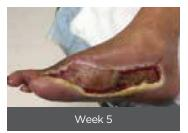

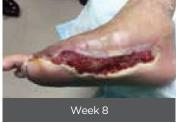

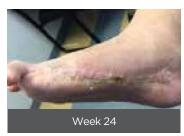

Silverman, A. (2017). Use of an Ovine Collagen with an Intact Extracellular Matrix (CECM) and negative pressure wound therapy (NPWT) as part of the wound management plan following limb salvage surgical intervention in high risk diabetic foot ulcers. Symposium on Advanced Wound Care - Spring, San Diego, CA.



#### **Left Hallux Amputation**

65-Year-old female diabetic. Amputation of left hallux, resulted in infection and subsequent partial metatarsal amputation. Managed with Endoform® plus NPWT for six weeks, then Endoform® alone. Closure at week 16.

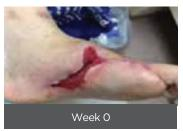

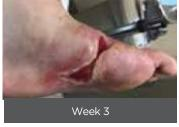

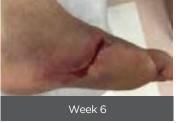

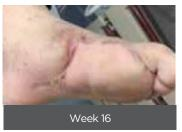

Silverman, A. (2017). Use of an Ovine Collagen with an Intact Extracellular Matrix (CECM) and negative pressure wound therapy (NPWT) as part of the wound management plan following limb salvage surgical intervention in high risk diabetic foot ulcers. Symposium on Advanced Wound Care - Spring, San Diego, CA.





# Negative Pressure Wound Therapy Clinical Evidence

#### **Abdominal Dehiscence**

56-Year-old male with dehisced mid-line incision. Application of Endoform® to the undermined areas, then NPWT. Undermining resolved by week 12.

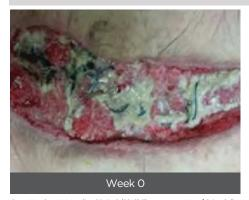

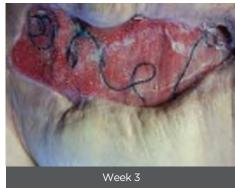

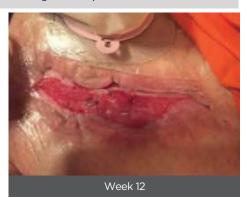

Gatan Mendoza, J., J. Landi and R. Rock (2018). The concurrent Use of Ovine Collagen Extracellular Matrix Dressing with Negative Pressure Wound Therapy on Three Acute Surgical Wounds. Symposium on Advanced Wound Care, Charlotte, NC.



#### **Abscess**

MRSA positive culture abscess to right post-thigh. Sharp debridement of necrotic tissue, then silver hydrogel for one week. Endoform® plus NPWT for four weeks. Wound closed at 10 weeks.

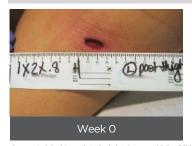

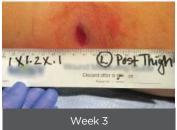

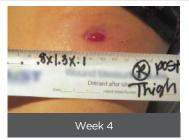

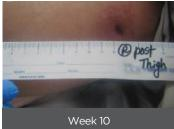

Curran, M., C. Rodriquez, O. J. Altschul, A. Fragen and F. Ercoll (2013). The Use of collagen dermal template with an ECM in various wounds in acute care and outpatient wound care settings. The Symposium on Advanced Wound Care, Denver, CO



#### **Dehiscence Secondary to Osteomyelitis**

Patient presented with wound dehiscence, secondary to osteomyelitis of the skull. Endoform® plus NPWT initiated. Beefy red granulation tissue filed the defect by week two.

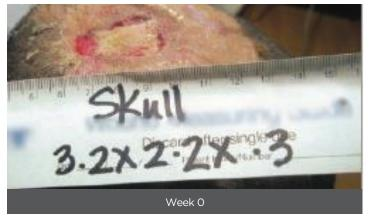

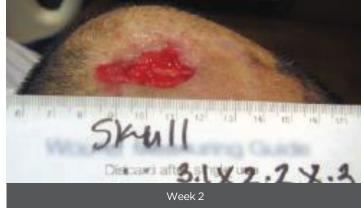

Curran, M., C. Rodriquez, O. J. Altschul, A. Fragen and F. Ercoll (2013). The Use of collagen dermal template with an ECM in various wounds in acute care and outpatient wound care settings. The Symposium on Advanced Wound Care, Denver, CO





## Negative Pressure Wound Therapy Application Notes

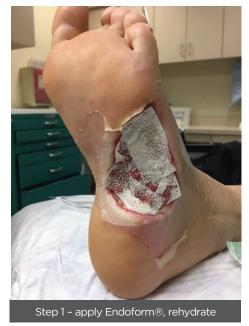

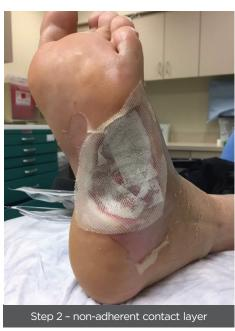

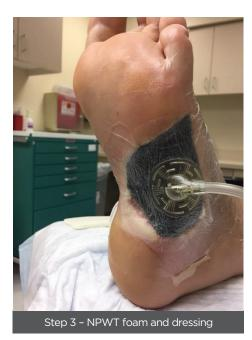



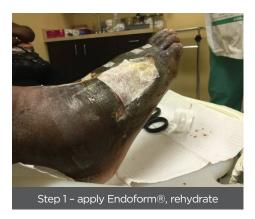

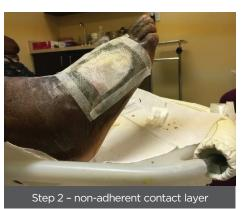

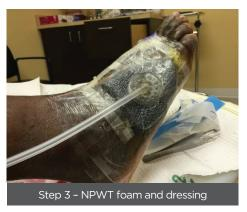

 $\label{likelihood} Zilberman, I. and N. Zolfaghari (2016). Innovative solutions in the management of wounds with exposed tendons utilizing ovine collagen extracellular matrix and gentian violet and methylene blue antibacterial foams. Symposium on Advanced Wound Care - Atlanta, GA.$ 



RX Only. Prior to use, be sure to read the entire Instructions For Use package insert supplied with the product.

For product questions, sampling needs, or detailed clinical questions concerning our products in the US, please call please call 1-877-627-6224 or email customerservice@aroabio.com.



AROA BIOSURGERY INC

7220 Trade Street, Suite 306, San Diego, CA 92121 1-877-627-6224 www.aroabio.com

MKT.1437.03 | March 2021

**Endoform**\* is a registered trademark of Aroa Biosurgery Limited.